

AG/LF



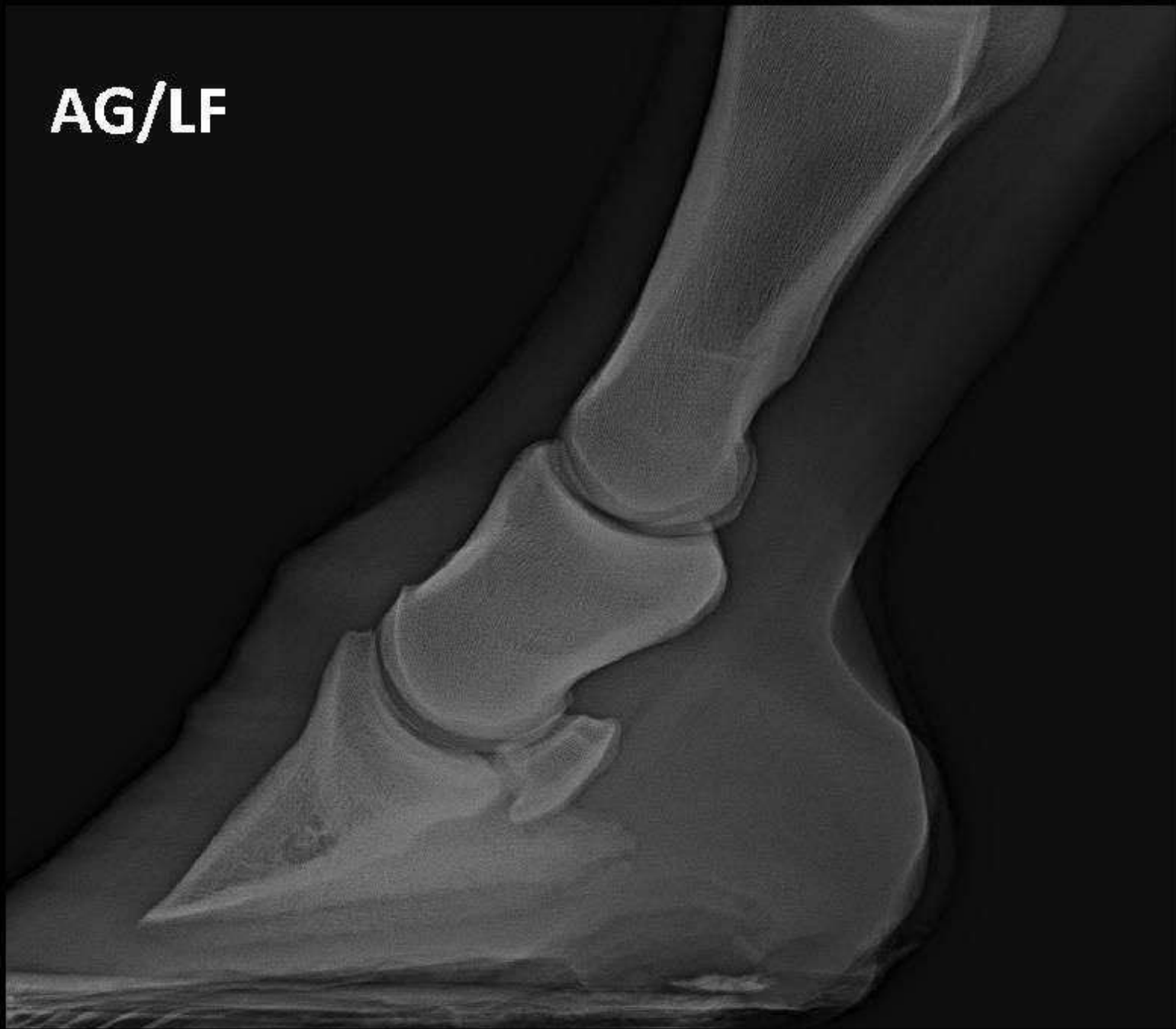

CLINIQUE VETERINAIRE BAYEUX

2024-08-13 14:36:56

DX

LOOKY DE LA VALLEE

AG/LF

CLINIQUE VETERINAIRE BAYEUX

2024-08-13 14:36:56

DX

LOOKY DE LA VALLEE

AG/LF

CLINIQUE VETERINAIRE BAYEUX

2024-08-13 14:36:56

DX

LOOKY DE LA VALLEE



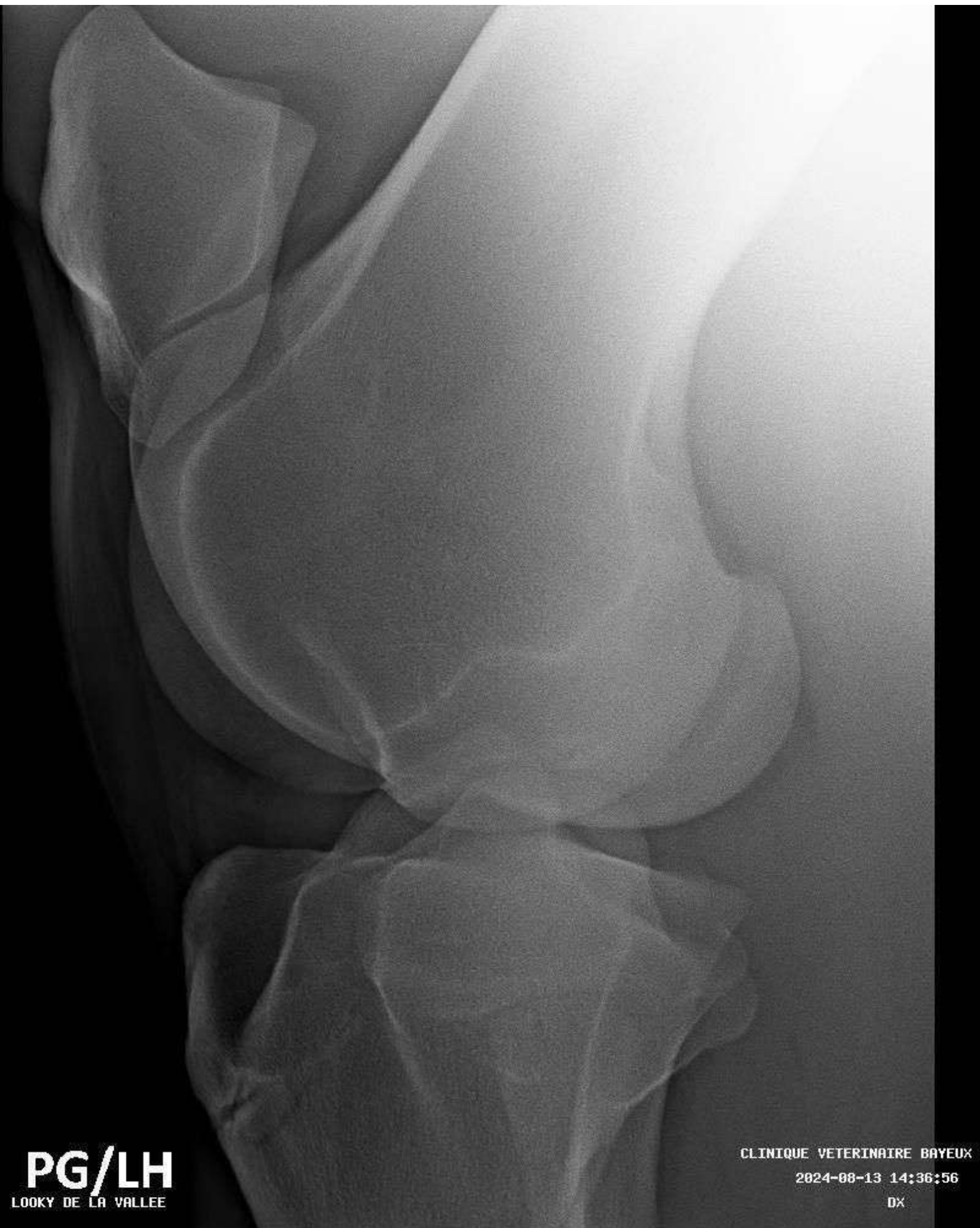

AG/LF

CLINIQUE VETERINAIRE BAYEUX

2024-08-13 14:36:56

DX

LOOKY DE LA VALLEE

AD/RF

CLINIQUE VÉTÉRINAIRE BAYEUX

2024-08-13 14:36:56

DX

LOOKY DE LA VALLEE

AD/RF

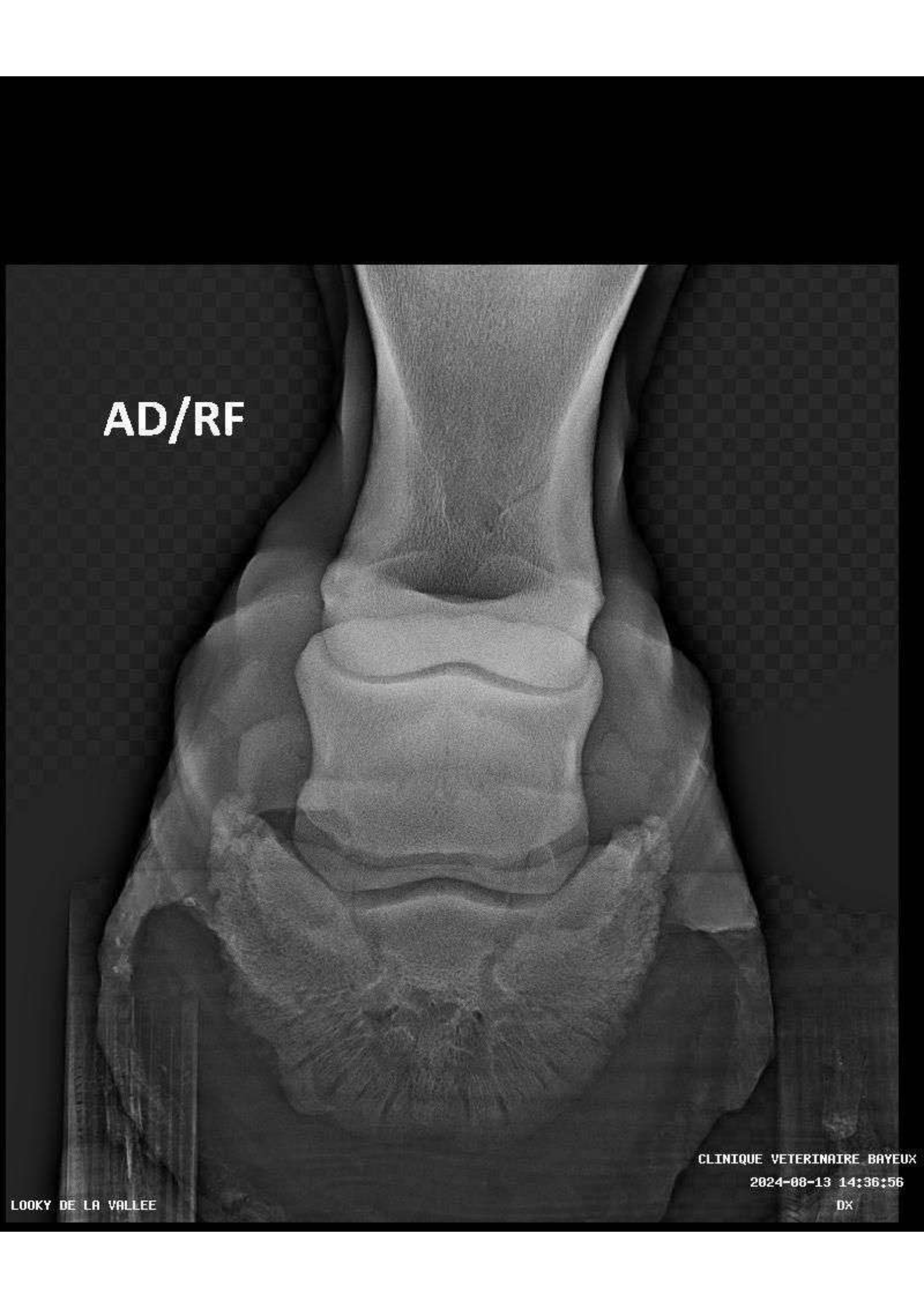

This is a black and white anteroposterior (AP) radiograph of a horse's knee joint. The image shows the distal femur at the top, the patella in the middle, and the proximal tibia at the bottom. The joint space is visible between the bones. The surrounding soft tissue and the horse's leg are also visible. The text 'AD/RF' is printed in white on the left side of the image.

CLINIQUE VETERINAIRE BAYEUX

2024-08-13 14:36:56

DX

LOOKY DE LA VALLEE



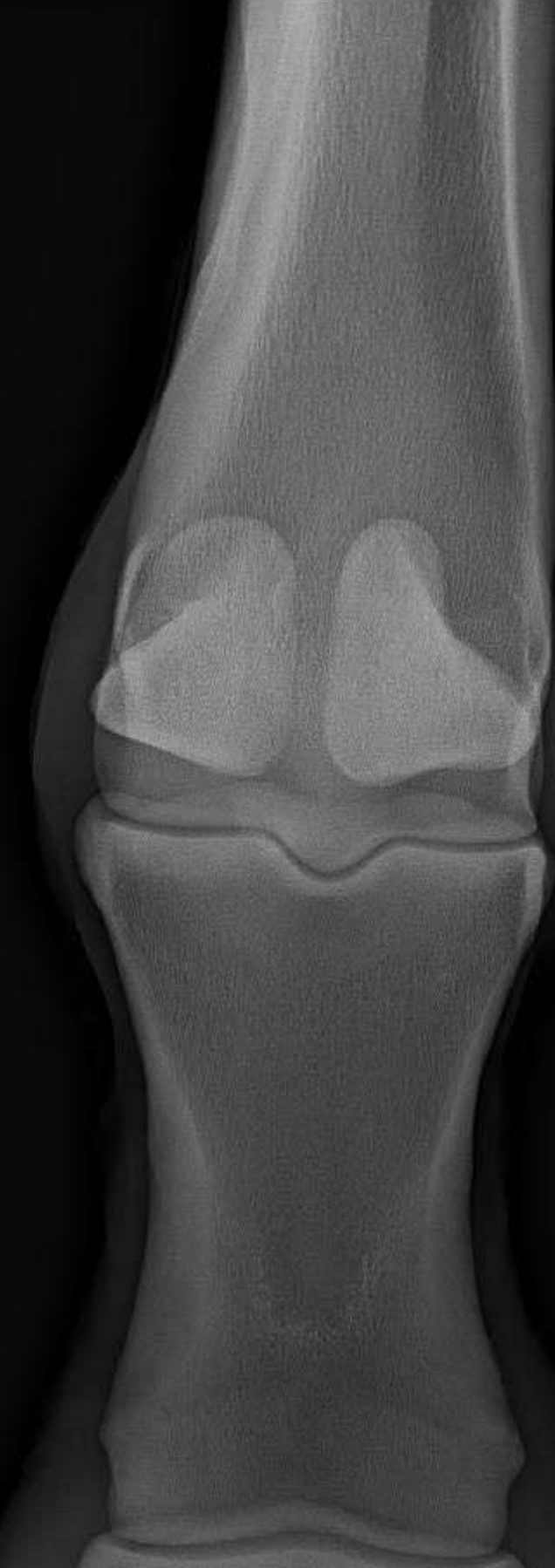

AG/LF

CLINIQUE VETERINAIRE BAYEUX

2024-08-13 14:36:56

DX

LOOKY DE LA VALLEE

AG/LF



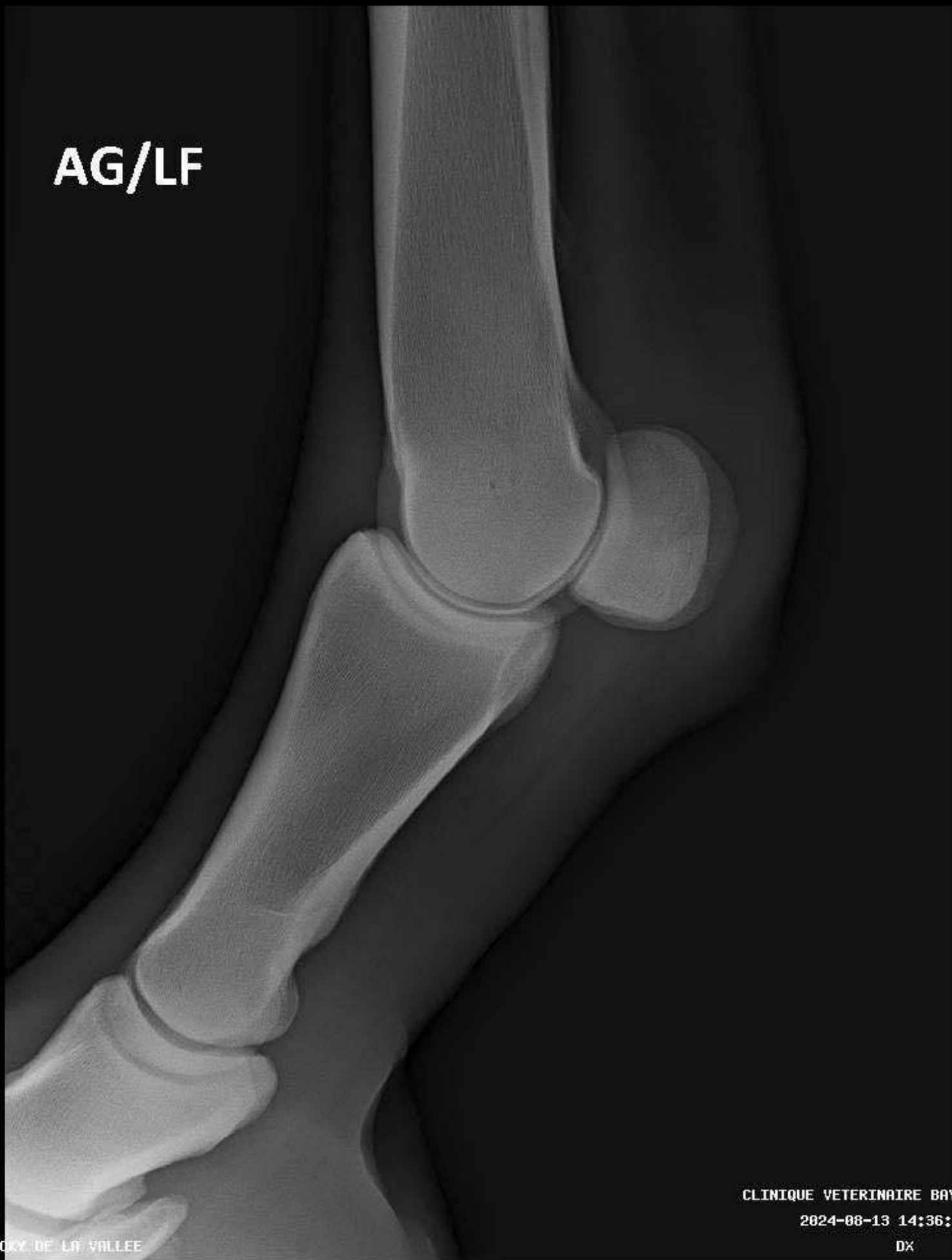

CLINIQUE VETERINAIRE BAYEUX

2024-08-13 14:36:56

DX

LOOKY DE LA VALLEE



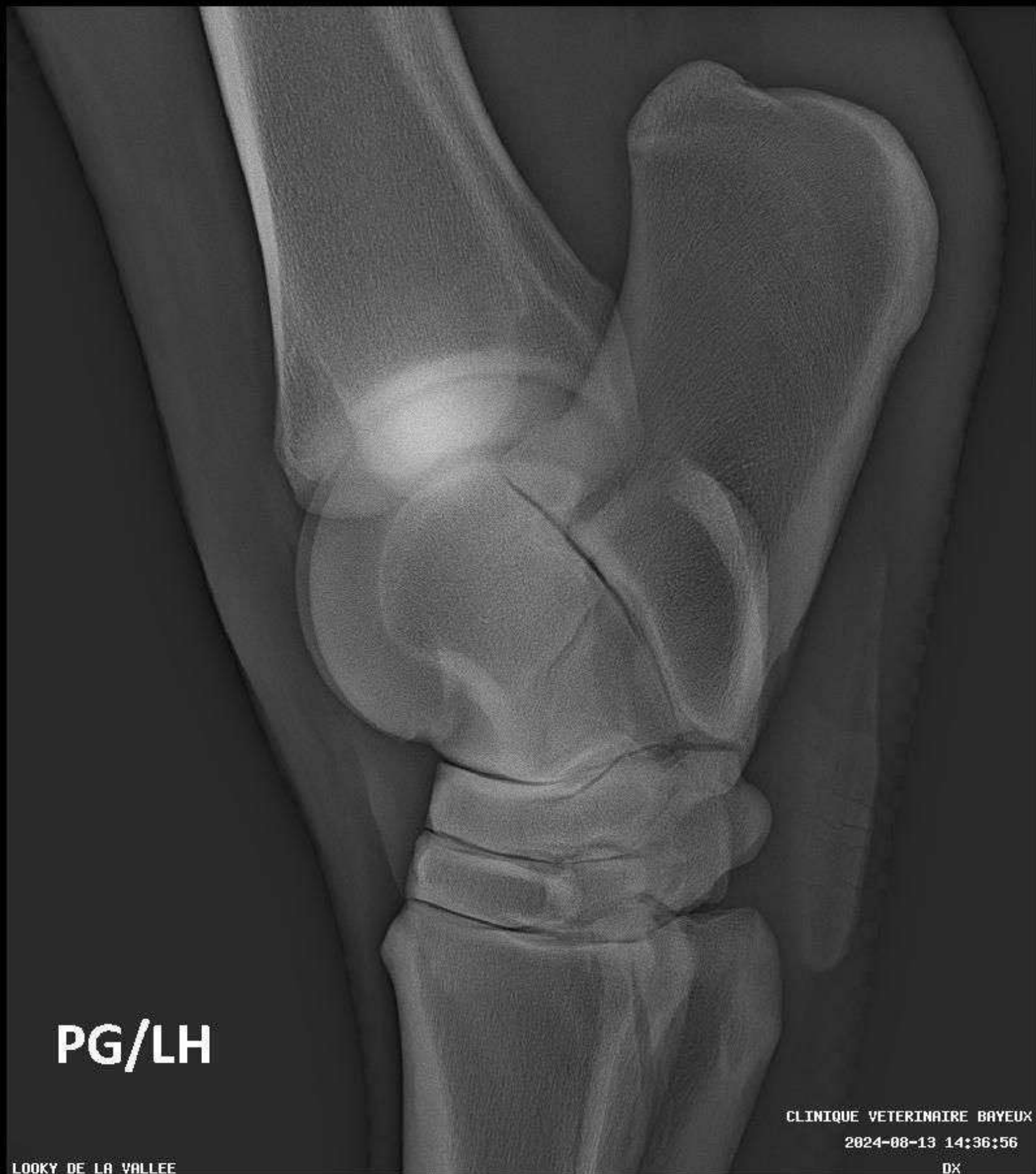

PG/LH

CLINIQUE VETERINAIRE BAYEUX

2024-08-13 14:36:56

DX

LOOKY DE LA VALLEE

PG/LH

CLINIQUE VETERINAIRE BAYEUX

2024-08-13 14:36:56

DX

LOOKY DE LA VALLEE



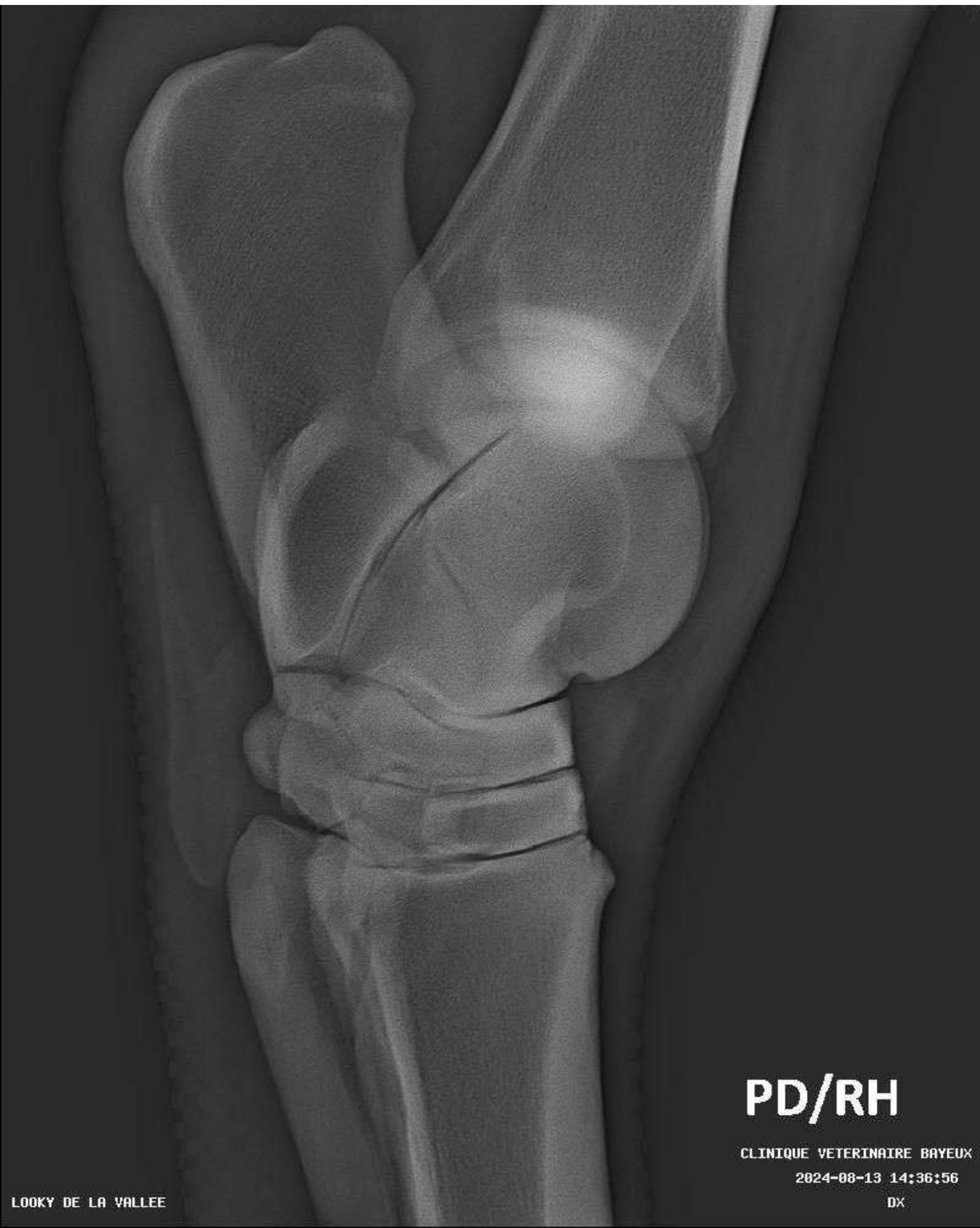

PD/RH

CLINIQUE VETERINAIRE BAYEUX

2024-08-13 14:36:56

DX

LOOKY DE LA VALLEE

AD/RF



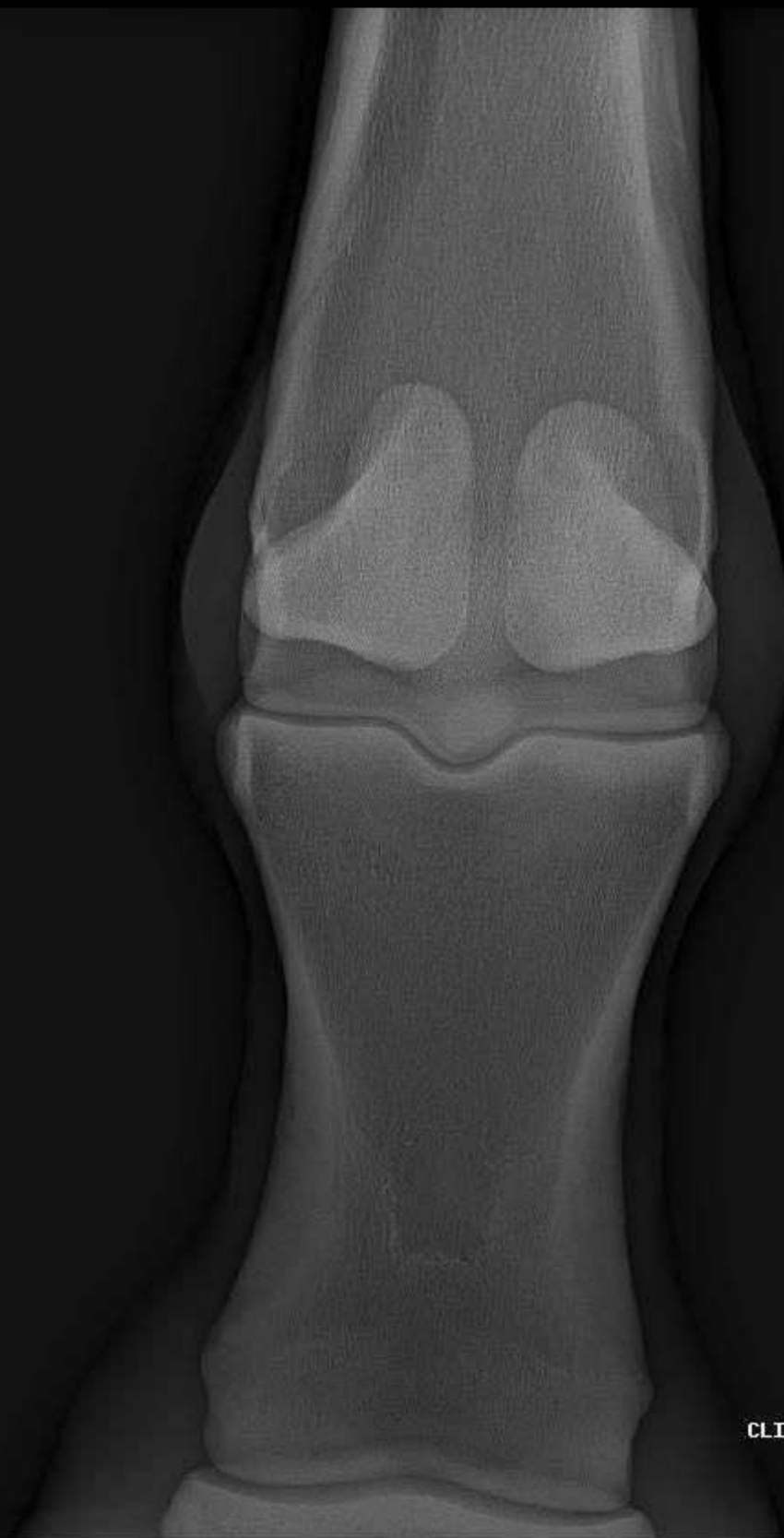

CLINIQUE VETERINAIRE BAYEUX

2024-08-13 14:36:56

DX

LOOKY DE LA VALLEE



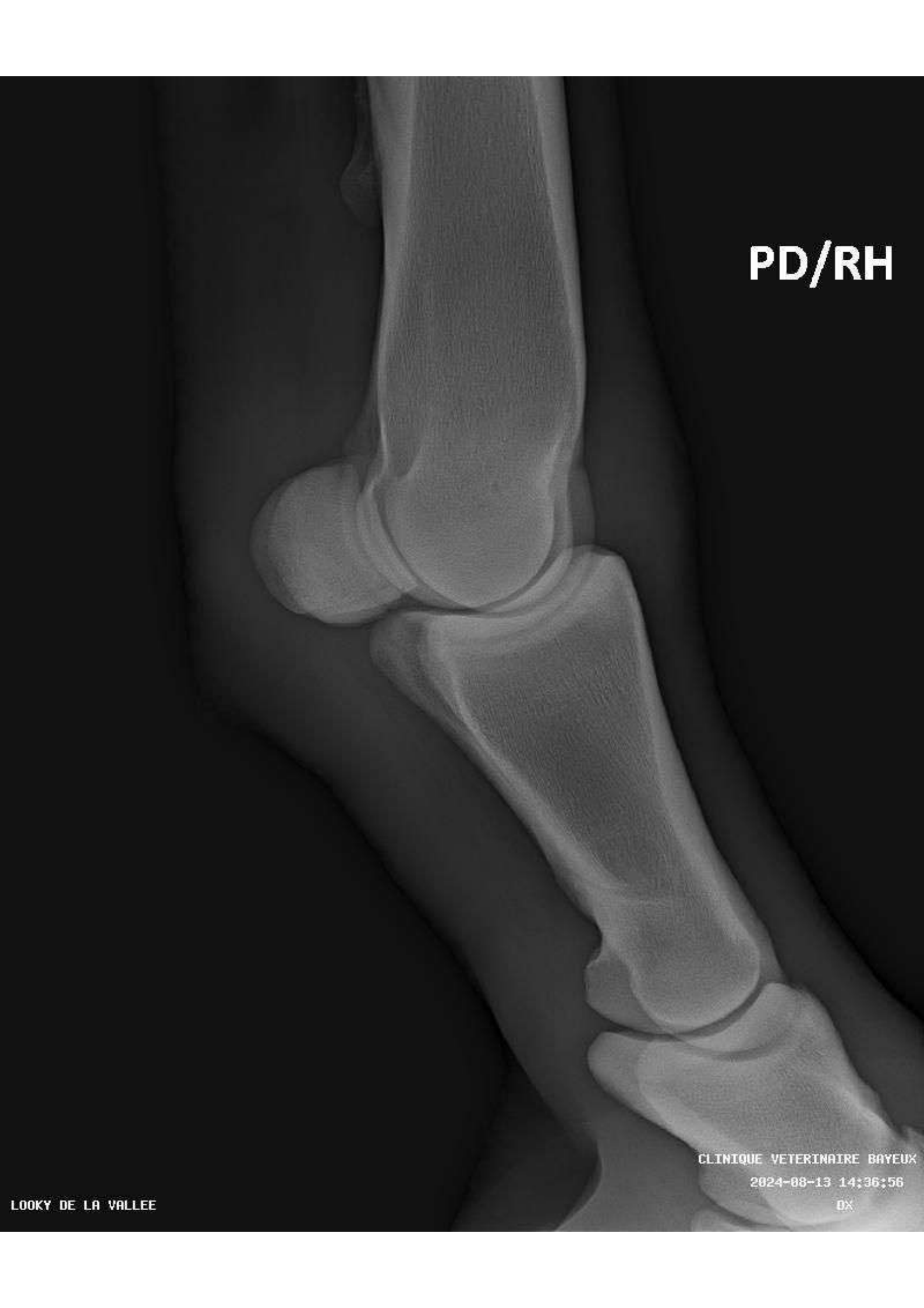

PD/RH

CLINIQUE VETERINAIRE BAYEUX

2024-08-13 14:36:56

DX

LOOKY DE LA VALLEE

AD/RF

CLINIQUE VETERINAIRE BAYEUX

2024-08-13 14:36:56

DX

LOOKY DE LA VALLEE



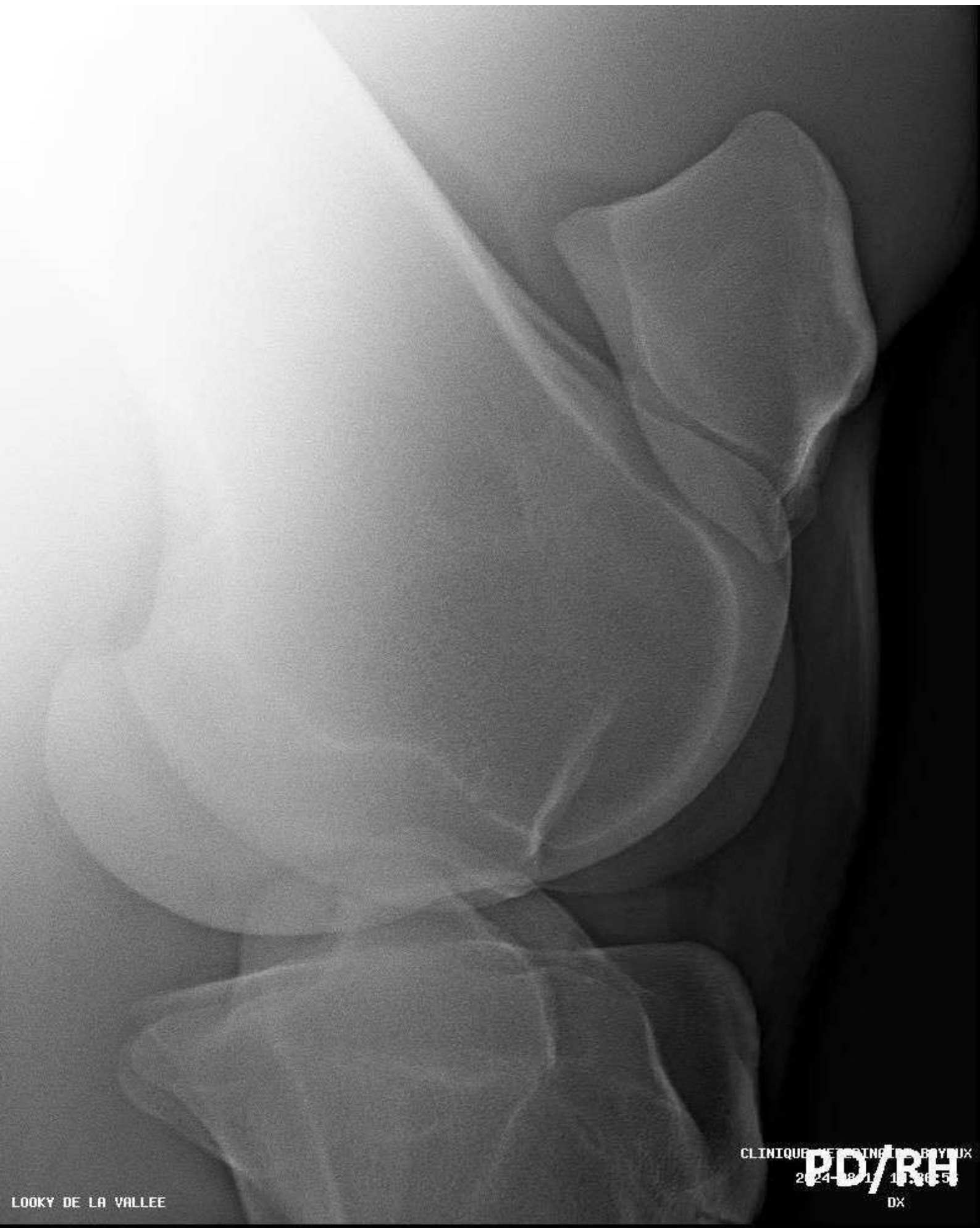

CLINIQUE VÉTÉRINAIRE BOYDUX
2024-09-11 10:30:55
PD/RH
DX

LOOKY DE LA VALLEE